

## Source imaging of seizure onset predicts surgical outcome in pediatric epilepsy



Lorenzo Ricci<sup>a,b</sup>, Eleonora Tamilia<sup>a</sup>, Michel Alhilani<sup>a,c</sup>, Aliza Alter<sup>d</sup>, M. Scott Perry<sup>e</sup>, Joseph R Madsen<sup>f</sup>, Jurriaan M Peters<sup>d</sup>, Phillip L Pearl<sup>d</sup>, Christos Papadelis<sup>a,e,g,h,\*</sup>

<sup>a</sup> Laboratory of Children's Brain Dynamics, Division of Newborn Medicine, Department of Medicine, Boston Children's Hospital, Harvard Medical School, Boston, MA, USA

<sup>b</sup> Unit of Neurology, Neurophysiology, Neurobiology, Department of Medicine, University Campus Bio-Medico of Rome, Rome, Italy

<sup>c</sup> The Hillingdon Hospital NHS Foundation Trust, London, UK

<sup>d</sup> Division of Epilepsy and Clinical Neurophysiology, Department of Neurology, Boston Children's Hospital, Harvard Medical School, Boston, MA, USA

<sup>e</sup> Jane and John Justin Neurosciences Center, Cook Children's Health Care System, Fort Worth, TX, USA

<sup>f</sup> Division of Epilepsy Surgery, Department of Neurosurgery, Boston Children's Hospital, Harvard Medical School, Boston, MA, USA

<sup>g</sup> School of Medicine, Texas Christian University and University of North Texas Health Science Center, Fort Worth, TX, USA

<sup>h</sup> Department of Bioengineering, University of Texas at Arlington, Arlington, TX, USA

### ARTICLE INFO

#### Article history:

Accepted 4 March 2021

Available online 28 April 2021

#### Keywords:

Electroencephalography

Pediatric Epilepsy

Source Localization

### HIGHLIGHTS

- Electric source imaging with low-density scalp EEG can approximate the seizure onset zone location in children with epilepsy.
- Electric source imaging with low-density scalp EEG can offer additive information about intracranial EEG placement and resection margins.
- Resection of the seizure onset zone localized non-invasively with low-density scalp EEG can predict outcome in children with epilepsy.

### ABSTRACT

**Objective:** To assess whether ictal electric source imaging (ESI) on low-density scalp EEG can approximate the seizure onset zone (SOZ) location and predict surgical outcome in children with refractory epilepsy undergoing surgery.

**Methods:** We examined 35 children with refractory epilepsy. We dichotomized surgical outcome into seizure- and non-seizure-free. We identified ictal onsets recorded with scalp and intracranial EEG and localized them using equivalent current dipoles and standardized low-resolution magnetic tomography (sLORETA). We estimated the localization accuracy of scalp EEG as distance of scalp dipoles from intracranial dipoles. We also calculated the distances of scalp dipoles from resection, as well as their resection percentage and compared between seizure-free and non-seizure-free patients. We built receiver operating characteristic curves to test whether resection percentage predicted outcome.

**Results:** Resection distance was lower in seizure-free patients for both dipoles ( $p = 0.006$ ) and sLORETA ( $p = 0.04$ ). Resection percentage predicted outcome with a sensitivity of 57.1% (95% CI, 34–78.2%), a specificity of 85.7% (95% CI, 57.2–98.2%) and an accuracy of 68.6% (95% CI, 50.7–83.5%) ( $p = 0.01$ ).

**Conclusion:** Ictal ESI performed on low-density scalp EEG can delineate the SOZ and predict outcome.

**Significance:** Such an application may increase the number of children who are referred for epilepsy surgery and improve their outcome.

© 2021 International Federation of Clinical Neurophysiology. Published by Elsevier B.V. This is an open access article under the CC BY-NC-ND license (<http://creativecommons.org/licenses/by-nc-nd/4.0/>).

**Abbreviations:** AUC, Area Under the Curve; CI, Confidence Interval; CT, Computerized Tomography; ESI, Electric Source Imaging; ldesi, Electric Source Imaging on Low-Density Scalp EEG; ldesi-SOZ, Seizure Onset Zone localized with Electric Source Imaging on Low-Density Scalp EEG; ECD, Equivalent Current Dipole; FDG-PET, <sup>18</sup>F-fluorodeoxyglucose positron emission tomography; FP, false positives; FN, false negatives; ICD, intracranial coverage decision; icESI-SOZ, Seizure Onset Zone localized with Electric Source Imaging on Intracranial EEG; MEG, Magnetoencephalography; NPV, Negative Predictive Value; NSF, Non Seizure-Free; OR, Odds Ratio; PPV, Positive Predictive Value; ROC, Receiver Operating Characteristic; SF, Seizure-Free; SOZ, Seizure Onset Zone; sLORETA, Standardized Low Resolution Electromagnetic Tomography; sLORETA-SOZ, Seizure Onset Zone localized with sLORETA Electric Source Imaging; SPECT, Single-Photon Emission Computed Tomography; SVM, Support Vector Machine; TN, True Negatives; TP, True Positives.

\* Corresponding author at: Jane and John Justin Neurosciences Center, Cook Children's Health Care System, 1500 Cooper St., Fort Worth, TX 76104, USA.

E-mail address: [christos.papadelis@cookchildrens.org](mailto:christos.papadelis@cookchildrens.org) (C. Papadelis).

<https://doi.org/10.1016/j.clinph.2021.03.043>

1388–2457/© 2021 International Federation of Clinical Neurophysiology. Published by Elsevier B.V.

This is an open access article under the CC BY-NC-ND license (<http://creativecommons.org/licenses/by-nc-nd/4.0/>).

## 1. Introduction

For patients with refractory epilepsy, surgical resection of the epileptogenic zone is a major therapeutic option, which may result in significant seizure improvement or freedom (Rosenow and Lüders, 2001; Téllez-Zenteno et al., 2005). To be successful, epilepsy surgery requires a comprehensive presurgical evaluation, which includes semiology, EEG, magnetic resonance imaging (MRI), and in some cases, functional neuroimaging with several techniques, such as single-photon emission computed tomography (SPECT), <sup>18</sup>F-fluorodeoxyglucose positron emission tomography (FDG-PET), and magnetoencephalography (MEG) (Rosenow and Lüders, 2001). However, presurgical tests are often insufficient to accurately localize the seizure onset zone, which is the most reliable estimator of the epileptogenic zone (Lüders et al., 2006; Ryvlin et al., 2014). Intracranial EEG is needed to serve this purpose (Engel, 1993a, 1993b), but is not free from surgical complications and only offers partial brain coverage (Cossu et al., 2005). The possibility to localize the SOZ with full-head non-invasive techniques would offer a decisive advantage in the surgical management of patients with refractory epilepsy.

Electric and magnetic source imaging are currently used for the non-invasive localization of the irritative zone, the brain area that generates interictal discharges. However, the irritative zone is relatively large and may overlap with the eloquent cortex. Moreover, it does not necessarily coincide with the SOZ (Rosenow and Lüders, 2001; Lüders et al., 2006). Electric source imaging on high-density EEG and magnetic source imaging with MEG have been shown to localize the SOZ with high precision (Pellegrino et al., 2016; Nemtsas et al., 2017; Duez et al., 2019; Plummer et al., 2019; Sohrabpour et al., 2020). Among others, Sohrabpour and colleagues (2020) recently showed that with high-density EEG and an advanced source imaging algorithm an averaged localization error for ictal imaging of ~7 mm can be obtained in adult patients with epilepsy. Similarly, Duez et al. (2019) showed that source imaging of ictal and interictal discharges using high-density EEG and MEG has accuracy similar to established imaging methods and provides clinically useful, new information in 34% of the patients. Nevertheless, MEG is limited by its short recording time that restricts the number of captured stereotyped seizures, its elevated cost, and the need for highly trained personnel. On the other hand, high-density EEG allows long-term monitoring, which enhances the likelihood to capture several stereotyped seizures, but requires high frequency of maintenance, time-consuming patient preparation, and long time to review the data (Chu, 2015).

Low-density scalp EEG is low cost and widely available to numerous epilepsy centers, but it has been long considered inadequate for a reliable localization of the SOZ (Song et al., 2015). Only recently, a few studies demonstrated the potential benefit of electric source imaging via low-density scalp EEG (ldESI) for the localization of interictal discharges (Russo et al., 2016; Baroumand et al., 2018; Tamilia et al., 2019) and the delineation of the SOZ in adults (Staljanssens et al., 2017; Sharma et al., 2018; Foged et al., 2020). Nevertheless, it has not been demonstrated yet the use of ldESI for delineating the SOZ non-invasively and offering prognostic information at the individual patient's level. The goal of this study is to assess the clinical utility of ldESI to localize the SOZ in children with refractory epilepsy prior to surgery. We hypothesize that ldESI can delineate the SOZ non-invasively before implanting intracranial EEG and its resection predicts outcome. To test our hypothesis, we: (i) localized the onsets of clinical seizures in children with known surgical outcome using ldESI; (ii) quanti-

fied their localization accuracy against the ground-truth given by electric source imaging on intracranial EEG (icESI); and (iii) evaluated whether resection of the SOZ defined by ldESI predicted outcome. We further estimated the added value of ldESI on ictal onset data compared to other presurgical evaluation techniques.

## 2. Material and methods

### 2.1. Patient cohort

We retrospectively reviewed the data of children with refractory epilepsy who underwent presurgical evaluation at the Epilepsy Center of Boston's Children Hospital (BCH) between April 2010 and February 2017. We selected patients who met the following criteria: (i) underwent long-term monitoring with low-density scalp EEG and intracranial EEG; (ii) had at least one focal seizure during both scalp EEG and intracranial EEG; (iii) had post-implantation computerized tomography (CT) and pre-operative MRI; (iv) underwent surgical resection and post-operative MRI; and (v) their two-years postsurgical follow-up was available. Patients were included without a priori selection of their surgical outcome. The study protocol received approval by BCH Institutional Review Board (IRB-P00022114).

### 2.2. Acquisition of scalp EEG and intracranial EEG

All patients underwent long-term monitoring with scalp EEG using the standard clinical setup with 19 electrodes, plus two fronto-temporal leads (FT9 and FT10) and four optionally added electrodes (i.e. F9, F10, P9, and P10). Data were recorded using the XLTEK EMU40 system (Natus Inc., USA) with a rate of 512 or 1024 Hz. Individual leads were placed according to the international 10/20 system. Impedances were kept < 10 K $\Omega$ . Reference and ground electrodes were placed in frontocentral areas.

Long-term monitoring with intracranial EEG was performed and planned after consensus of BCH multidisciplinary epilepsy team due to a perceived need for better definition of the SOZ and/or eloquent regions. Intracranial EEG was recorded with subdural grids and strips (2.3-mm exposure diameter, 10-mm distance; Ad-Tech., USA) and/or depth electrodes (10 contacts: 1.1-mm diameter, 3–5 mm inter-distance; Ad-Tech., USA), using LITEK NeuroWorks (Natus Inc., USA) and sampling rate between 500 and 2000 Hz. Both ldESI and icESI were performed retrospectively; thus, they did not influence surgical planning.

### 2.3. MRI and co-registration with EEG

MRIs were acquired before and after surgical resection with magnetization-prepared rapid acquisition gradient-echo sequences (MPRAGE; TE = 1.74 ms, TR = 2, 520 ms, voxel size = 1 × 1 × 1 mm) using a 3 T scanner (TIM TRIO, Siemens AG, Germany) (Prabhu and Mahomed, 2015). No head tracking data were collected for scalp EEG. The electrode locations were manually co-registered with the patient's pre-operative MRI (Tamilia et al., 2019) based on the MNI coordinates of the 10–20 system, as defined on the Colin27 brain (Holmes et al., 1998). For intracranial EEG, we determined the location of each contact by co-registering post-implantation CT (voxel size = 0.5 × 0.5 × 0.5 mm) with pre-operative MRI (Tamilia et al., 2018, 2019, 2020; Alhilani et al., 2020) on *Brainstorm* (Tadel et al., 2011).

## 2.4. Resection and post-surgical outcome

The resection margins were decided prospectively based on patient's presurgical evaluation and long-term intracranial EEG monitoring, independently from this study. We delineated the resection by co-registering pre- and post-operative MRIs. Post-surgical outcome was determined based on the most recent follow-up visit using Engel scale (Engel, 1993a, 1993b) and dichotomized into seizure-free (SF; Engel 1) and non-seizure-free (NSF; Engel  $\geq 2$ ).

## 2.5. Identification of seizure onset

The scalp and intracranial EEG were reviewed for electro-clinical seizures by two neurophysiologists blind to the clinical data and to each other's marking (L.R. and A.A.). Scalp and intracranial EEG seizures were then further reviewed for the correct marking of the seizure onset by a senior epileptologist (J.M.P.). The seizure onset was defined as a sudden change of activity that was distinct from the preceding background, followed by an evolution of this activity in both frequency and amplitude (Verma and Radtke, 2006). Offline data pre-processing was performed with *Brainstorm* (Tadel et al., 2011) and included: DC removal, 60-Hz notch filter, bandpass filter between 1 and 70 Hz, removal of bad channels, EEG re-reference to average, and correction for heartbeat and eye-blink artifacts using Independent Component Analysis (Nemtsas et al., 2017).

## 2.6. Forward models

We extracted the cortical surfaces from each patient's pre-operative MRI using *Freesurfer* (Dale et al., 1999) and constructed a realistic head model (boundary elementary model) with *Open-MEEG* (Gramfort et al., 2010) using three layers (scalp, outer skull, and inner skull) for scalp EEG and one layer (inner skull) for intracranial EEG (Tamilia et al., 2019). A grid of volume points that sampled the full brain was generated in *Brainstorm* (Tadel et al., 2011).

## 2.7. Electric source imaging of ictal onset activity

Electric source imaging was performed for each seizure (separately for scalp and intracranial EEG) by a neurophysiologist (L. R.) not involved in any aspects of the clinical care of patients under examination and blind to the clinical data and the surgical outcome. We aimed to localize epileptiform activity during the epochs of earliest ictal changes (Fig. 1A). To identify the frequency band of each earliest ictal change (or predominant ictal frequency), we computed the time-frequency decomposition of each channel around seizure onset (Fig. 1B). Then, we selected the channel showing the largest energy change at seizure onset (Gotman et al., 1993; Fujiwara et al., 2012; Pellegrino et al., 2016) and the frequency band showing the largest energy change determined the predominant ictal frequency (Fig. 1B). Seizures where the onset was diffused to several distant electrodes or masked by extensive muscular artifacts were not considered. By following previously described methodology (Beniczky et al., 2013; Nemtsas et al., 2017), we band-pass filtered the signals  $\pm 1$  Hz around the predominant ictal frequency (Fig. 1C). For each seizure, we marked the timing of all negativity peaks with similar voltage map distributions by looking at the earliest onset channel (Alhilani et al., 2020) (Fig. 1C). Ictal waves with similar voltage map distributions within each seizure were then averaged aligned to the negative peak. We localized each seizure onset with equivalent current dipole (ECD) (Hämäläinen et al., 1993), the localization method with the longest history in clinical practice (Barth et al., 1982;

Knowlton et al., 1997; Stefan et al., 2003), using dipole scanning performed from the initial ascending slope to the negativity peak of the averaged signal (Beniczky et al., 2013). The dipole with the highest goodness-of-fit (GOF) (Tamilia et al., 2019) was selected for each seizure and defined the location of each seizure source (Fig. 1D). Only dipoles with  $GOF \geq 60\%$  or forming a cluster (Almubarak et al., 2014) (Fig. 2A) were used for further analysis (Rikir et al., 2014; Tamilia et al., 2019).

Finally, the coordinates of all seizures' sources localized with the IdESI defined the patient's non-invasively localized SOZ (IdESI-SOZ). Similarly, all the seizures captured during the long-term intracranial EEG were localized with icESI. The sources of these seizures defined the *ground-truth* SOZ (icESI-SOZ). Further details about the icESI method can be found in our previous work (Alhilani et al., 2020).

## 2.8. Localization accuracy of IdESI-SOZ to ground-truth SOZ

The localization accuracy of IdESI-SOZ ( $Err_{loc}$ ) was calculated as the minimum Euclidean distance of each IdESI-SOZ dipole from the *ground-truth* given by the icESI-SOZ (Fig. 2B-C). Only SF patients were considered in this analysis as proof of successful delineation and coverage of the SOZ. We also estimated the localization precision of IdESI within three different ranges of accuracy by calculating the percentage of dipoles showing an accuracy below 15 mm, 25 mm, and 35 mm.

## 2.9. Prognostic value for outcome

The distance of each IdESI dipole from the resection was calculated as its minimum Euclidean distance from the resected volume ( $D_{res}$ , Fig. 2D). The resection percentage was calculated as the proportion of dipoles showing  $D_{res} < 10$  mm, to account for the spatial resolution of electrical source imaging (ESI) (cm-range), and the brain shift that can occur after resective surgery. To assess whether the IdESI-SOZ resection predicts the outcome of each individual patient, we built receiver operating characteristic (ROC) curves on the resection percentage. We considered seizure freedom following resection to be the *ground truth*, i.e. unambiguous proof of resection of the epileptogenic zone. Thus, we regarded as: (i) true positives (TP), SF patients with high resection percentage (i.e. complete resection); (ii) true negatives (TN), NSF patients with low resection percentage (i.e. incomplete resection); (iii) false positives (FP), NSF patients with complete resection; and (iv) false negatives (FN), SF patients with incomplete resection. The following performance metrics were estimated in terms of outcome prediction: (i) sensitivity ( $TP/(TP + FN)$ ), (ii) specificity ( $TN/(TN + FP)$ ), (iii) positive predictive value [ $PPV = TP/(TP + FP)$ ], (iv) negative predictive value [ $NPV = TN/(TN + FN)$ ]; and (v) accuracy [ $(TN + TP)/(TP + FP + TN + FN)$ ]. The ROC curve point showing the highest combination of predictive values was selected as the optimum cut-off value to differentiate low vs. high resection percentage (incomplete vs. complete resection). Finally, we build the non-parametric ROC curve in order to estimate the 95% confidence interval (CI) for the Area Under the Curve (AUC), sensitivity, specificity, and accuracy of the IdESI-SOZ resection using the "pROC" package in R. CIs were computed with the method defined by DeLong et al (1988).

## 2.10. Standardized Low-Resolution Electromagnetic tomography (sLORETA)

Each seizure was also localized using sLORETA, a source imaging technique which belongs to a family of inverse solution procedures modelling 3D distributions of EEG sources over the brain volume (Pascual-Marqui et al., 1994). For each patient, we deter-



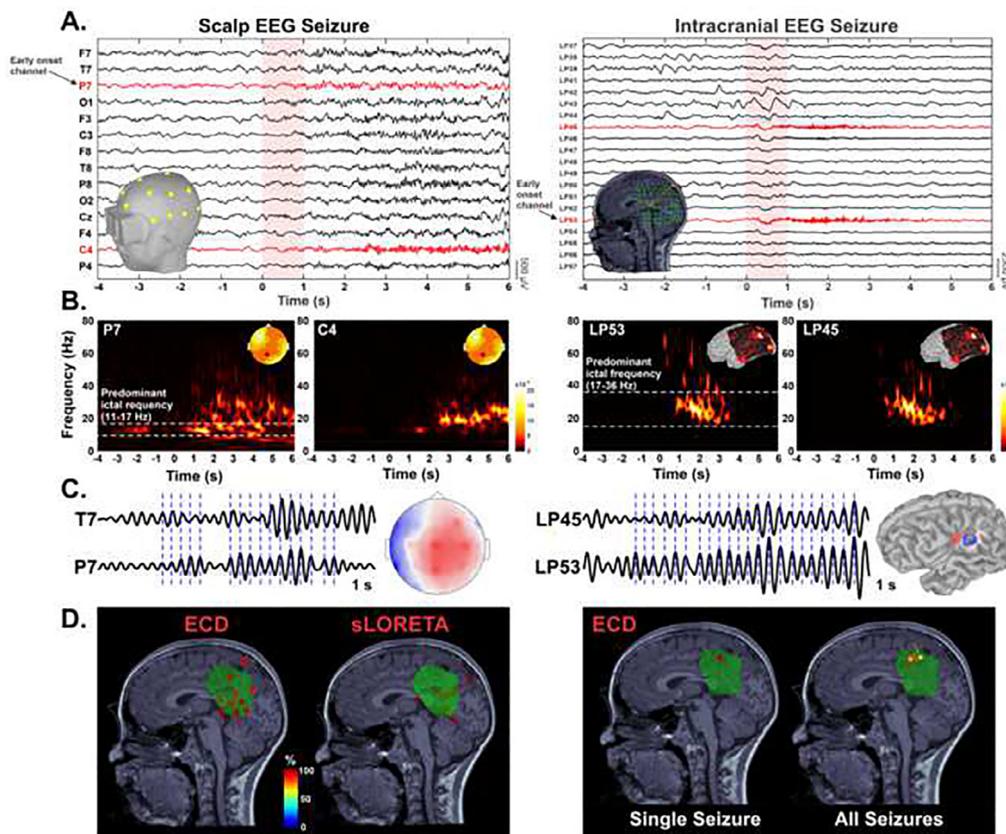

**Fig. 1.** Identification of ictal onset and seizure onset zone (SOZ) localization. A. Seizure onset (vertical red highlight area) on low-density scalp EEG and intracranial EEG (selection of a  $-4$  s to  $6$  s time window). B. Morlet time–frequency decomposition for identification of the frequency band of interest (white horizontal dotted lines). C. Ictal waves filtered  $\pm 1$  Hz around the predominant frequency and corresponding voltage map distribution. Ictal discharges are marked at the negativity peak for averaging (blue vertical dotted lines). D. Source localization of SOZ: comparison between Equivalent Current Dipole (ECD) and Standardized Low-Resolution Electromagnetic Tomography sLORETA in a patient with focal medical refractory epilepsy. Left: Source localization of all seizures from patient #27 using ECD and sLORETA. ECDs are color-coded based on their goodness of fit (GOF). The sLORETA panel displays the volume points showing  $> 90\%$  of the maximum sLORETA value. Resected volume (green volume) defined by marking volume points corresponding to resection cavity on the postsurgical MRI co-registered with the presurgical MRI. Right: Source localization (ECD) of averaged ictal waveform peak for the intracranial seizure shown in panel A. Source localization (ECD) of all intracranial seizures for this patient.

mined the sources of each seizure's onset that was captured by low-density EEG as the volume points showing  $> 99\%$  of the maximum sLORETA value. Then, all these volume points were merged into a single sLORETA solution per patient (sLORETA-SOZ). The distance of sLORETA-SOZ from the resection was calculated as its minimum Euclidean distance from the resected volume ( $D_{res}$ ). We also calculated the Euclidean distance between the sLORETA and the ECD solution for each patient. Fig. 1D shows an example of the sLORETA findings compared to ECD for patient #27.

### 2.11. Clinically defined SOZ (clinical-SOZ)

The clinical-SOZ was prospectively determined during the long-term intracranial EEG monitoring. Pediatric epileptologists identified the SOZ contact/s as those showing the earliest change from the background activity associated with each clinical seizure captured, independently from this study. For each patient, we determined the clinical-SOZ location as the coordinates of all SOZ contact/s (Alhilani et al., 2020).

### 2.12. Additive value of ldESI-SOZ

To estimate the additive clinical value of ldESI-SOZ before intracranial EEG implantation, we evaluated its anatomical concordance with the standard reference provided by intracranial EEG

coverage, with respect to the other non-invasive tests typically performed in clinical practice (Fig. 3): (i) long-term video EEG monitoring (clinical reading of ictal onset at the sensor level); (ii) MRI (structural lesions); (iii) interictal FDG-PET (area/s of low metabolism); and (iv) ictal SPECT (area/s of ictal activation). The concordance of these tests with the reference was classified as following: (i) *sublobar concordance* (findings in same sublobe/s); (ii) *lobar concordance* (findings in same lobe/s but different sublobe/s); (iii) *partial concordance* (findings in same lobe/s but also different lobe/s); or (iv) *discordance* (findings in different lobe/s or negative results). We defined in total 20 sublobar regions (Agirre-Arrizubieta et al., 2009; Rikir et al., 2014).

To estimate the additive clinical value of ldESI-SOZ before surgery, we evaluated its anatomical concordance with the resection in respect to the other non-invasive techniques typically performed in clinical practice (Fig. 3). Concordance with the resection was determined as aforementioned. To estimate the value of the different techniques in guiding intracranial coverage and resection, we built a ROC curve on the level of concordance to predict surgical outcome (SF vs. NSF). We estimated the sensitivity, specificity, PPV, NPV, and accuracy of each localization technique. Finally, we evaluated the anatomical concordance of ldESI-SOZ with the clinical reading of SOZ (clinical-SOZ) and built a ROC curve on the level of concordance to predict surgical outcome (SF vs. NSF). We estimated its sensitivity, specificity, PPV, NPV, and accuracy.



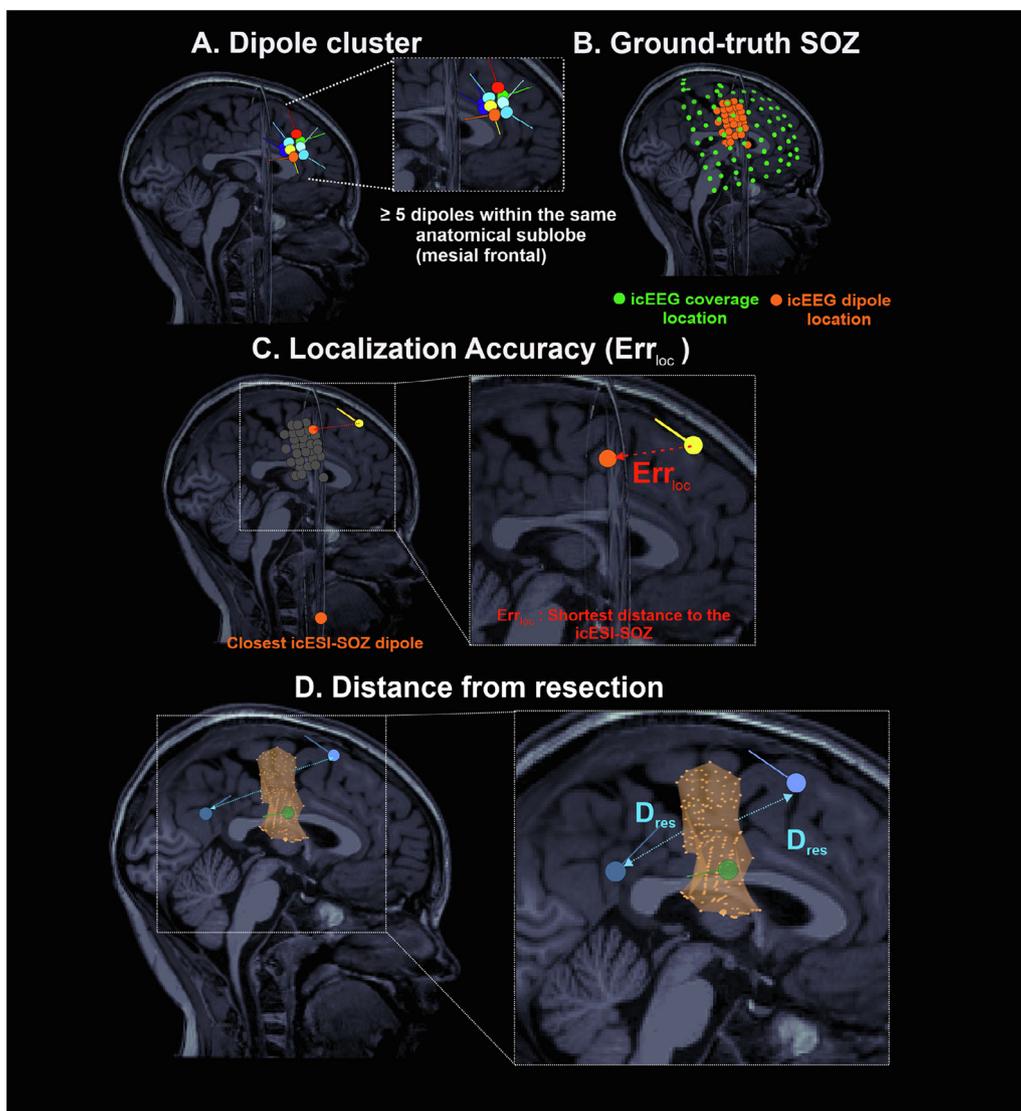

**Fig. 2. Electric source imaging localization metrics.** A. Equivalent Current Dipoles (ECDs) of ictal discharges classified as forming a *cluster* when displaying a group of  $\geq 5$  dipoles within the same anatomical sublobe. B. Ground-truth seizure onset zone (icESI-SOZ) defined by dipoles (orange) localized from intracranial EEG electrodes (green). C. Localization accuracy ( $Err_{loc}$ ) defined as the Euclidean distance (red arrow) of each Electric Source Imaging on Low-Density Scalp EEG (IdESI-SOZ) dipole (yellow) from the closest ground-truth SOZ dipole (orange). D. Distance of each SOZ dipole from resection cavity defined by the Euclidean distance of each dipole from the closest points of the resected volume ( $D_{res}$ , light blue arrow). Resected volume (orange volume) defined by marking volume points corresponding to resection cavity on the postsurgical MRI co-registered with the presurgical MRI. icEEG = intracranial EEG.

### 2.13. Cross-validation and performance estimation

ROC curve analysis was employed as feature optimization method to determine the optimal threshold that differentiates SF from NSF patients. Feature optimization methods require cross-validation to be generalizable to the entire population in exam (Zhdanov et al., 2020). For this reason, we designed a classification method based on the combination of radial basis function kernel-based support vector machines (SVMs) and leave-one-out cross-validation using the Statistics and Machine Learning Toolbox in Matlab (2010). We trained a radial basis function SVM classifier for each of our ROC curve features' source (i.e. IdESI-SOZ resection percentage; concordance of IdESI-SOZ, long-term video EEG interpretation, MRI, FDG-PET, SPECT with the reference standards) to achieve maximum balanced accuracy (mean of sensitivity and specificity) and estimated its performance using cross-validation. To evaluate the gain in predictive power provided by the IdESI-

SOZ we performed SVM classification and cross-validation using different combinations of ESI and presurgical techniques (i.e. IdESI-SOZ + PET; IdESI-SOZ + SPECT; IdESI-SOZ + MRI, IdESI-SOZ + long-term video EEG interpretation).

### 2.14. Statistical analysis

Mann-Whitney U test was used to compare continuous variables between SF and NSF patients, while  $\chi^2$  test was used to compare categorical variables. Wilcoxon sing-rank test was used to compare continuous variables for IdESI-SOZ. Fisher's exact test was used to test the association between the use of combined subdural grids and depth electrodes and the concordance of IdESI-SOZ with the resection.

Wilcoxon sing-rank test was then used to compare the averaged  $D_{res}$  between sLORETA and dipoles IdESI-SOZ for all patients. Logistic regression was used to assess the association between  $D_{res}$  and



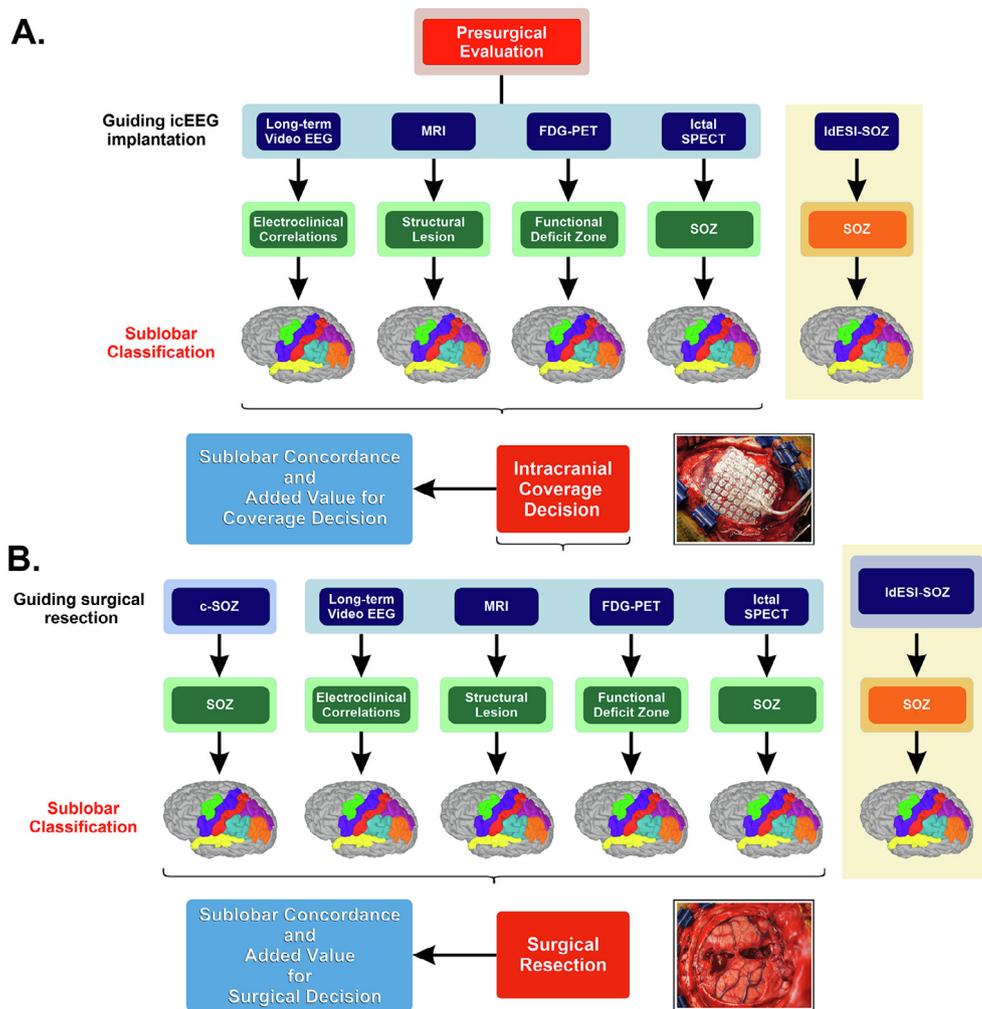

**Fig. 3. Presurgical evaluation process for localizing the epileptogenic zone and assessing patient's suitability for surgery.** A. Phase 1 investigations. Non-invasive techniques include clinical reading of ictal conventional scalp EEG long-term monitoring, Magnetic Resonance imaging (MRI), ictal Single-Photon Emission Computed Tomography (SPECT) and interictal 18F-fluorodeoxyglucose positron emission tomography (FDG-PET) imaging. Localization results of each technique and Electric Source Imaging on Low-Density Scalp EEG (IdESI-SOZ) compared in terms of anatomical concordance with intracranial EEG coverage (phase 1 reference standard) to assess whether IdESI-SOZ may offer additional non-redundant information about intracranial EEG coverage decision. B. Phase 2 investigations. Intracranial EEG refers to clinical reading of SOZ from intracranial EEG recordings that display the earliest ictal changes from background activity. Non-invasive investigation techniques and IdESI-SOZ compared in terms of anatomical concordance with the surgical resected area (phase 2 reference standard) to assess whether IdESI-SOZ may offer additional non-redundant information about decision on surgical resection margins. icEEG = intracranial EEG; c-SOZ = clinical reading of SOZ from intracranial electrodes; SOZ = seizure onset zone.

the patient's outcome including other confounding variables (i.e. age, gender, duration of epilepsy, seizures' frequency, resection volume, lesion on MRI, and temporal vs. extra-temporal/multilobar resection). Fisher's exact test was used to verify the association between the resection (above optimum cut-off) of IdESI-SOZ and outcome. Furthermore, Fisher's exact test was used for each presurgical evaluation technique (i.e. IdESI-SOZ, clinical EEG reading, MRI, FDG-PET, SPECT, and clinical-SOZ) to assess whether concordance with the reference standard was associated with the outcome. We also performed ordered logistic regression, where the level of concordance (sublobar > lobar > partial > discordant) with the reference was set as predictor of outcome. Finally, the results of cross-validated areas under the curves (AUCs) of each presurgical evaluation technique were compared with IdESI-SOZ using Wilcoxon sign-rank test.

Statistical analysis was performed using SPSS v. 20 (Chicago, IL). Significance level was set at  $p < 0.05$ . Bonferroni correction for multiple comparisons was applied when needed. Results are reported as mean  $\pm$  standard deviation, or median (interquartile range) for

non-normally distributed data. Shapiro-Wilk W test was used to check for normality.

### 3. Results

#### 3.1. Patient cohort

Thirty-five patients (14 females) satisfied all selection criteria. Clinical and demographic characteristics of our cohort are reported in Table 1. Twenty-one patients (60%) were SF after surgery. The age at surgery was  $11.88 \pm 5.67$  years and the duration from epilepsy onset to surgery was  $7.26 \pm 5.26$  years, without differences between SF and NSF patients ( $p = 0.85$  and  $p = 0.21$ ). Twenty-five patients (71.4%) had abnormal MRI with different histopathological diagnoses (Table 1), without association with outcome ( $p = 0.44$ ). No association between the outcome and limited resection due to overlap with the eloquent cortex and/or vascular structures was found ( $p = 0.49$ ). Ictal SPECT and FDG-PET results were

available for 29 and 30 patients respectively. The mean resection volume did not differ between SF and NSF patients ( $28.75 \pm 18.8$   $\text{cm}^3$  and  $23.69 \pm 29.24$   $\text{cm}^3$ ;  $p = 0.54$ ). Scalp EEG was performed with 25 electrodes in 10 patients and 21 electrodes in 25 patients. Intracranial EEG was performed with an average of  $117 \pm 6.2$  electrodes per patient.

### 3.2. Localization accuracy and precision of IdESI

A total of 183 scalp EEG seizures and 273 intracranial EEG seizures were analyzed for all patients (total = 456; Table 1). Among them, 180 scalp EEG seizures and 177 intracranial EEG seizures met the GOF and/or clustering selection criteria and were further analyzed (total = 357, Table 1). The number of seizures recorded was not associated with outcome (scalp EEG:  $p = 0.41$ ; intracranial EEG:  $p = 0.85$ ). The localization accuracy of IdESI-SOZ to *ground-truth* ( $\text{Err}_{\text{loc}}$ ) was  $30.7 \pm 17.5$  mm. We found a localization precision to ground-truth of 6% for an accuracy below 10 mm, 20% for an accuracy below 15 mm, 41% for an accuracy below 25 mm, and 68% for an accuracy below 35 mm (Fig. 4A).

### 3.3. Resection and post-surgical outcome

We observed that IdESI-SOZ was closer to the resected volume in SF compared to NSF patients (Fig. 4B):  $D_{\text{res}}$  was 9.1 mm (5.6–22.5 mm) in SF patients and 24.2 mm (14.8–34 mm) in NSF patients ( $p = 0.004$ ). Logistic regression showed that  $D_{\text{res}}$  of IdESI-SOZ dipoles predicts outcome (OR: 0.91; CI: 0.83–0.99;  $p = 0.04$ ) without interaction between  $D_{\text{res}}$  and clinical covariates on outcome (Table 2): a shorter  $D_{\text{res}}$  was associated with better outcome (seizure-freedom). The resection percentage was higher in SF than NSF patients (61.5% [16.5–88.7%] vs. 16.5% [0–42.5%];  $p = 0.04$ ; Fig. 4C). ROC curve analysis showed that *resection percentage* of IdESI-SOZ predicted outcome (Fig. 4D) with a sensitivity of 57.1% (95% CI, 34–78.2%), a specificity of 85.7% (95% CI, 57.2–98.2%), and an accuracy of 68.6% (95% CI, 50.7–83.5%) (AUC = 0.71; 95% CI, 0.53–0.88%;  $p = 0.01$ ) (Table 2).

### 3.4. Comparison of ECD with distributed source modelling

The mean distance of sLORETA solution from the corresponding source localization through ECD was 25.6 mm. We found no difference between the  $D_{\text{res}}$  derived from ECD model and sLORETA-SOZ for both NSF ( $p = 0.26$ ) and SF ( $p = 0.11$ ) patients (Fig. 4E). We also found that, similarly to ECDs, sLORETA-SOZ were closer to the resection in SF compared to NSF patients (Fig. 4E):  $D_{\text{res}}$  was 20.1 mm (11.3–25.5 mm) in SF patients and 38.6 mm (12.8–48.1 mm) in NSF patients ( $p = 0.04$ ).

### 3.5. Additive value of IdESI-SOZ for intracranial coverage decision and surgical decision

The levels of concordance of each non-invasive technique with the intracranial coverage are summarized in Fig. 5A and listed in Supplementary Table 1. Cross-validated ROC curves showed that IdESI-SOZ presented the best classification performance among non-invasive localization techniques (PPV = 60%; NPV = 75%; Fig. 5B) and the highest AUC (AUC = 0.7; 95% CI, 0.69–0.72;  $p < 0.0001$ ; see Table 3). The gain in prognostic accuracy given by the combination of IdESI-SOZ with other techniques is summarized in Table 3. The ordered logistic regression on the level of concordance (sublobar > lobar > partial > discordant) showed an association between outcome and level of concordance of IdESI-SOZ with the reference (OR: 2.2; 95% CI: 1.1–4.6;  $p = 0.03$ ; Fig. 5C); this was not found for all the other techniques (Table 3).

The levels of concordance of each different technique with the surgical decision are summarized in Fig. 5D and listed in Supplementary Table 1. Cross-validated ROC curves showed that sublobar concordance of IdESI-SOZ with resection presented the best classification performances in predicting outcome: IdESI-SOZ showed PPV of 91.7% and NPV of 56.5% (AUC = 0.82; 95% CI, 0.82–0.83;  $p = 0.01$ ). Fig. 5E shows the ROC curves for all presurgical techniques. IdESI-SOZ presented the highest AUCs among other localization techniques (AUC = 0.82; 95% CI, 0.82–0.83;  $p < 0.0001$ ; see Table 3). The gain in prognostic accuracy given by the combination of IdESI-SOZ with other techniques is summarized in Table 3. Logistic regression also showed significant OR for IdESI-SOZ (OR: 3.3; 95% CI: 1.5–7.2;  $p = 0.003$ ) (Fig. 5F), but not for any of the other presurgical techniques (Table 3). The use of both subdural grids and depth electrodes for intracranial coverage was not associated with the sublobar concordance of IdESI-SOZ with the surgical resection (31.8% vs. 38.5%,  $p = 0.73$ ; subdural grids or depth electrodes vs. both).

Finally, the sublobar concordance of IdESI-SOZ with the clinical reading of SOZ from intracranial electrodes also predicted seizure-freedom with a sensitivity of 76.2%, a specificity of 71.4%, and an accuracy of 74.3% (AUC = 0.79).

## 4. Discussion

This study shows that ESI performed on ictal recordings with the widely available low-density EEG can delineate the SOZ non-invasively with adequate precision and has the potential to predict the surgical outcome of children with refractory epilepsy undergoing surgery. This notion derives from our main findings showing that: (i) IdESI-SOZ has good concordance with the *ground-truth* SOZ (68% within 35 mm); (ii) IdESI-SOZ localizes the area to resect for achieving seizure freedom with ~10 mm accuracy; (iii) *resection percentage* of IdESI-SOZ predicts outcome; (iv) the concordance between the IdESI-SOZ and intracranial coverage predicts outcome; and (v) the concordance between IdESI-SOZ with the resection predicts outcome.

### 4.1. Localization accuracy of IdESI-SOZ

ESI requires adequate sampling and coverage of the electric field at the head surface in order to be sufficiently accurate (Song et al., 2015). Several previous studies highlighted the clinical value of ESI with high-density EEG in localizing the SOZ (Pellegrino et al., 2016; Nemtsas et al., 2017; Duez et al., 2019; Plummer et al., 2019; Sohrabpour et al., 2020). The International Federation of Clinical Neurophysiology recommends the use of the 10–10 system with 64–128 electrodes for source localization purposes also for pediatric cohorts (Seeck et al., 2017). This notion is supported by recent studies showing that ESI with high-density EEG can localize the SOZ with an error of ~7 mm (Sohrabpour et al., 2020). Yet, the possibility to localize the SOZ with simple source localization methods, such as the ECD, and low-cost neuroimaging techniques (i.e. scalp low-density EEG with  $\leq 20$  channels and no co-registration between patient's head anatomy and sensor's location) would offer a significant diagnostic boost for all epilepsy centers that lack access to advanced neurophysiological methods.

Previous studies demonstrated that low-density scalp EEG can localize spikes accurately and facilitate presurgical evaluation (van Mierlo et al., 2017; Sharma et al., 2018; Tamilia et al., 2019). Unlike spikes, seizures represent an arduous challenge for source imaging mainly due to their low signal-to-noise ratio and high temporal dynamics (ictal activity propagates rapidly). Despite these challenges, the potential clinical value of IdESI on ictal patterns has recently gained ground (Beniczky et al., 2013;

**Table 1**  
Patient clinical characteristics, outcome, and standard diagnostic work-up.

No.	Sex	Duration epilepsy to surgery (years)	Age at surgery (years)	Seizure pattern	Semiology suspected focus	MRI	LTM	FDG-PET	SPECT	Pathology	# icEEG electrodes (SDE + DE)	Resection	Engel Outcome	Follow-up months	Ictal events			Ictal events after screening for GOF and clusters		
															Total, n	MEEG, n	icEEG, n	Total, n	MEEG, n	icEEG, n
1	F	2	5	Multiple daily	Left T	Left T	Left F C T	Not done	Left T	FCD	90 (DE)	Left: LT, OI	1a	24	9	1	8	9	1	8
2	M	1	10	Multiple daily	Right F C	Right F	Right F C	Not done	Right C P	DNET	144 + 10	Right: MsF	1a	31	9	5	4	8	5	3
3	F	9	9	Daily to weekly	Left hemisphere	Left MT	Bi-temporal L > R	Left T	Left T	Subependymal heterotopia + HS	140 (DE)	Left: MT	4	24	24	2	22	21	1	20
4	M	8	17	Multiple daily	Non-localizing	Left T	Left F C T	Left T	Left ST	Ganglioglioma grade I	72 + 20	Left: LT, MT	1a	28	11	6	5	10	6	4
5	F	2	15	Daily to weekly	Left T	Left T O	Left T	Left T	Non-conclusive	FCD + vascular malformation	96 + 10	Left: MT	1a	53	6	4	2	6	4	2
6	M	2	2	Multiple daily	Left F	Left F C	Left F C	Left C	Non-conclusive	FCD + Low grade Glioma	80 (SDE)	Left: IF, IP, OI	1a	74	14	13	1	14	13	1
7	F	2	18	Daily to weekly	Left T	Negative	Left FT	Left T	Left T	NS	88 (SDE)	Left: MT	1a	29	10	5	5	9	5	4
8	M	4	6	Multiple daily	Left hemisphere	Left F	Left hemisphere	Left T P	Non-localizing	FCD	120 (SDE)	Left: IF	3	74	35	10	25	14	10	4
9	M	4	16	Multiple daily	Left T	Left T	Left T	Left T	Left MT	HS	80 (SDE)	Left: MT	1a	39	8	3	5	8	3	5
10	M	11	15	Weekly to monthly	Left F	Negative	Left F	Left MT	Bi-temporal	FCD	88 (SDE)	Left: MT	2b	25	3	1	2	3	1	2
11	M	12	16	Daily to weekly	Left F	Negative	Left T	Left T	Left T	NS	88 (SDE)	Left: IF	3	36	7	5	2	7	5	2
12	M	16	17	Daily to weekly	Non-localizing	Right PO	R posterior quadrant	Not done	Right P	NS	128 (SDE)	Right: LT, MT	3	48	4	2	2	4	2	2
13	F	8	9	Daily to weekly	Right F	Right MsF	Bi-frontal R > L	Left F	Left T	FCD	112 + 10	Right: MsF	1b	42	2	1	1	2	1	1
14	F	14	18	Daily to weekly	Non-localizing	Left F	Bi-frontal L > R	Non-localizing	Left F	FCD	144 + 10	Left: IF	2a	24	26	4	22	18	4	14
15	F	8	14	Weekly to monthly	Left C	Negative	Left C P	Left MT	Bi-temporal mesial	NS	72 (SDE)	Left: MP, SP	1a	24	23	2	21	11	2	9
16	M	3	3	Multiple daily	Non-localizing	Negative	L posterior quadrant	Left T	Not done	FCD	96 (SDE)	Left: LT, MT, IP, OI	1a	24	21	8	13	11	8	3
17	M	3	11	Multiple daily	Right hemisphere	Left T P	Bi-frontal > R	Left T P	Left P	Encephalomalacia	72 + 30	Left: IF, SMG	1a	40	14	5	9	14	5	9
18	F	2	3	Multiple daily	Non-localizing	Multifocal	L anterior quadrant	Multifocal	Right T, Right F	TSC II	120 (SDE)	Left: IF, OF	1a	24	10	8	2	10	8	2
19	M	3	4	Daily to weekly	Left F	Left AC	Left F T	Non-localizing	Right T	FCD	56 + 10	Left: MsF, AC	3	24	29	12	17	26	12	14
20	M	4	11	Daily to weekly	L hemisphere	Left T	Left FT	Left MT	Left MT	NS	112 + 10	Left: MT	3	24	13	8	5	13	8	5
21	M	11	11	Daily to weekly	Temporal	Left F T P	Left T	Not done	Non-lateralizing	Perinatal stroke + FCD	136 (SDE)	Left: LT, MT	2	37	6	4	2	6	4	2
22	M	17	22	Weekly to monthly	L hemisphere	Left C P	Left F C	L hemisphere	Left MT	FCD	88 + 30	Left: LC	1a	24	7	1	6	4	1	3
23	F	11	12	Daily to weekly	Non-localizing	Negative	Left F	Left F	Left FT	FCD	70 (DE)	Left: OF, MF	1a	24	8	5	3	8	5	3
24	M	10	11	Weekly to monthly	Left T	Left MT	Left T	Left T	Left T	FCD + HS	92 (SDE)	Left: MT	1a	46	4	3	1	4	3	1
25	M	11	16	Daily to weekly	Frontal	Negative	Left F	L inferior frontal	Left MT, Right F P O	FCD	227 (DE)	Left: OI	3	24	14	4	10	6	4	2
26	F	8	22	Weekly to monthly	R hemisphere	Multifocal	Right F	Right T	Right T	NS	120 (SDE)	Right: SF, MF	2	24	3	2	1	3	2	1
27	M	1	9	Daily to weekly	Left C P	Left F P	Left C P	Left SP, IP	Not done	Polymicrogyria	64 + 60	Left: SP, IP	1b	60	17	10	7	16	10	6
28	F	1	6	Multiple daily	R hemisphere	Right: OI	Right F	Not done	Right OI	FCD	72 + 40	Right: IF, OI	2	31	11	5	6	9	5	4
29	M	1	3	Multiple daily	Right F	Right SP	Right F C P	Right F	Right F	FCD	138 (SDE)	Right: SF, MF, MsF, OF	3	24	16	6	10	7	6	1
30	F	12	15	Multiple daily	Frontal	Negative	Left FT	Bi-temporal > R	Not done	NS	212 (DE)	Left: MF, OF	2	27	12	1	11	8	1	7
31	M	18	20	Daily to weekly	Non-localizing	Left MO	Left T	Left MO	Not done	FCD	162 (DE)	Left: IP, MO	1a	24	39	12	27	32	12	20
32	F	1	7	Weekly to monthly	Left T	Left MF, IF, OI	Left FT	Left OI, LT	Left T	FCD	164 (DE)	Left: OI	1a	25	9	3	6	6	3	3
33	M	8	14	Daily to weekly	L hemisphere	Right P	Right C	Right F P	Right P	FCD	102 (DE)	Right: SP, IP	1a	24	15	7	8	14	7	7
34	F	15	18	Daily to weekly	L hemisphere	Left F	Left F	Left F	Left F	FCD	72 + 40	Left: MF	1a	24	9	8	1	7	6	1
35	M	11	11	Weekly to monthly	Left C	Left IF	Left MT	Non-localizing	Left IF	NS	72 + 24	Left: IF, LT	1a	24	8	7	1	8	7	1
<b>All</b>															<b>456</b>	<b>183</b>	<b>273</b>	<b>357</b>	<b>180</b>	<b>177</b>

M: male, F: Female; L: left, R: right; MRI: Magnetic Resonance Imaging; LTM: LTM video EEG monitoring; FDG-PET = 18F-fluorodeoxyglucose positron emission tomography; SPECT = Single-Photon Emission Computed Tomography; ldEEG: low-density scalp EEG; icEEG: intracranial EEG; SDE = subdural electrodes; DE: depth electrodes; GOF = Goodness of Fit; FCD: focal cortical dysplasia; NS: non-specific changes; DNET: dysembryoplastic neuroepithelial tumor; HS: hippocampal sclerosis; TSC: tuberous sclerosis complex; F = frontal, T = temporal, C = central, P = parietal, O = occipital, FC = fronto-central; LT = lateral temporal, MT = mesial temporal, SF = superior frontal, MF = middle frontal, IF = inferior frontal, MsF = Mesial Frontal, LC = lateral central, SP = superior parietal, IF = inferior parietal, MP = mesial parietal, MO = mesial occipital, OI = opercularinsular region, SMG = supramarginal gyrus.



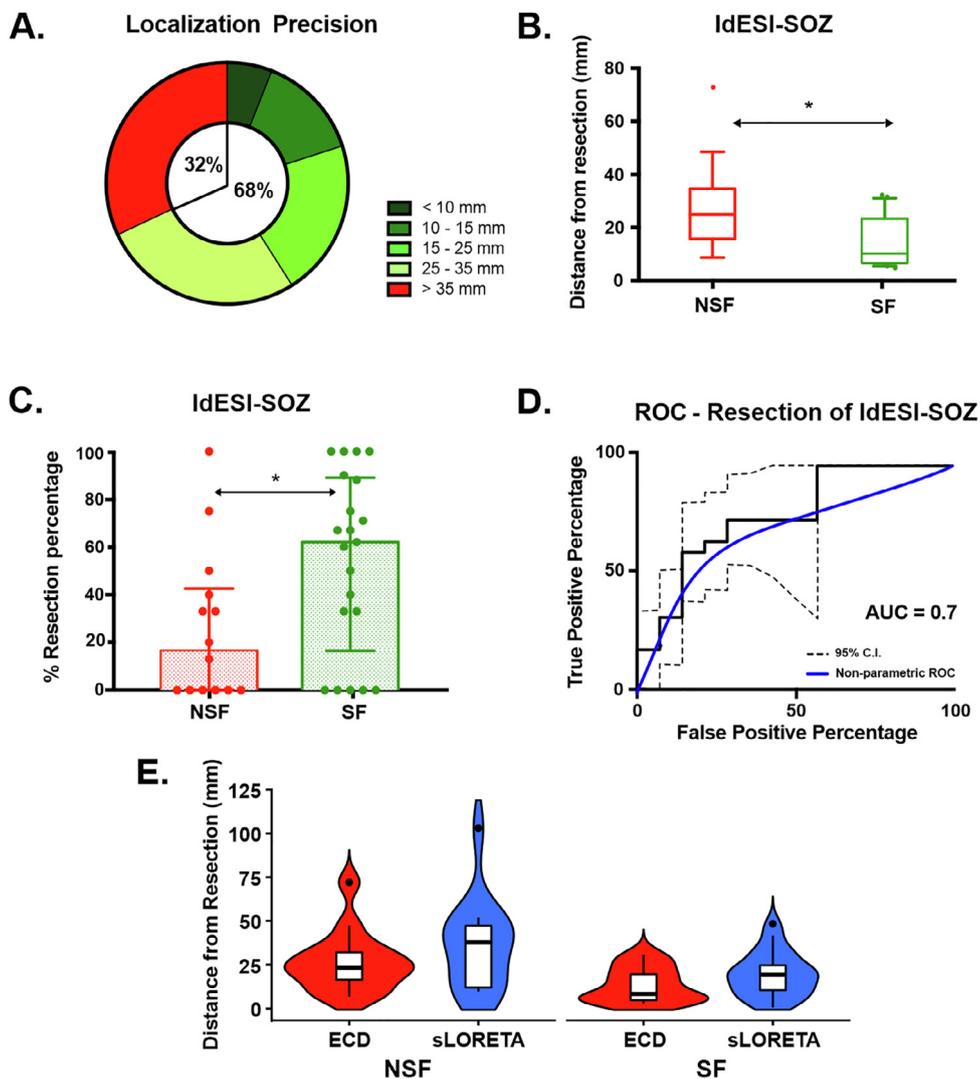

**Fig. 4. Source localization results for Electric Source Imaging on Low-Density Scalp EEG (IdESI-SOZ).** A. Localization precision of IdESI-SOZ. B. Boxplot distributions of distance from resection ( $D_{res}$ ) between non-seizure-free (NSF) and seizure-free (SF) patients comparing IdESI-SOZ results. We found significant differences in  $D_{res}$  based on surgical outcome. Circles denote values that are farther than 1.5 interquartile ranges. C. Boxplot distributions of resection percentage for IdESI-SOZ dipoles. We found that SF patients had resected significantly more SOZ dipoles compared to NSF patients. Circles denote mean resection percentage values for each patient. D. Receiver operating characteristic (ROC) curve analysis of the resection percentage of IdESI-SOZ dipoles for the prediction of outcome (black line). Non-parametric ROC curve (blue line) and 95% Confidence Interval (C.I.; dotted black lines) are shown. AUC = Area Under the Curve. E. Boxplot and violin plot distributions of IdESI-SOZ distance from resection ( $D_{res}$ ) between SF and NSF patients derived from Equivalent Current Dipole (ECD) (red) and Standardized Low-Resolution Electromagnetic Tomography sLORETA (blue). Circles denote values that are farther than 1.5 interquartile ranges. No differences in  $D_{res}$  were found between ECD and sLORETA. For both techniques, we found significant differences in  $D_{res}$  based on surgical outcome. SOZ = seizure onset zone.

Staljanssens et al., 2017; Sharma et al., 2018; Foged et al., 2020). Among others, Sharma et al., showed that ictal ESI using low-density scalp EEG has high feasibility and its localization accuracy is similar to conventional neuroimaging methods (i.e. MRI, PET and SPECT) (Sharma et al., 2018). Similarly, Foged et al. (2020), suggested that IdESI-SOZ can provide non-redundant information in one third of patients undergoing presurgical evaluation. Yet, there is a lack of knowledge concerning the clinical utility of IdESI to quantitatively delineate the SOZ margins in children. Our study shows for the first time that a well-established and widely used technology (i.e. low-density scalp EEG), which is available in every epilepsy center, can provide comparable findings with more advanced and costly methods that require well-trained personnel and tedious experimental procedures, which are often unsuitable

for pediatric use. We present here solid evidence that ESI with low-density EEG can achieve an accuracy of ~30 mm in localizing the SOZ for pediatric patients with refractory epilepsy. Considering the mean width of the parahippocampal gyrus as 11–21 mm (Ono et al., 1990), we can assume that IdESI-SOZ grants a localization precision of ~2 times a gyral width, which is within the two most proximal gyri. Such a precision highlights the capacity of IdESI-SOZ to localize primary epileptic foci with sufficient accuracy for guiding the placement of intracranial recordings. These findings indicate that simple source localization techniques, such as the ECD, and low-cost neuroimaging methods (i.e. low-density EEG) can provide useful clinical information regarding the localization of the epileptogenic zone during the presurgical evaluation of children undergoing epilepsy surgery.

**Table 2**  
Logistic regression and ROC curve analysis.

Logistic Regression Predictor of outcome	IdESI-SOZ		
	Adjusted Odds Ratio	95% C.I.	p-value
D <sub>res</sub> [mm]	0.91	0.83–0.99	0.04
Gender (female vs male)	2.14	0.27–17.05	0.47
Duration of epilepsy to surgery (years)	0.96	0.79–1.16	0.7
Seizure frequency (md vs dw)	0.91	0.11–7.56	0.93
Seizure frequency (md vs wm)	3.73	0.24–57.29	0.34
Resection volume (cm <sup>3</sup> )	1.00	0.96–1.04	0.82
MRI lesion (l vs nl)	0.32	0.04–2.7	0.29
Type of resection (T vs extraT)	1.57	0.29–9.32	0.62
ROC curve analysis	Resected*	Not Resected*	
SF (%)	12 (57)	9 (43)	
NSF (%)	2 (14)	12 (86)	
AUC (95% C.I.) *	0.71	(0.53–0.88)	
NPV (95% C.I.)	57.1	(34–92.5)	
PPV (95% C.I.)	85.7	(57.2–94.2)	
Specificity (95% C.I.)	85.7	(57.2–98.2)	
Sensitivity (95% C.I.)	57.1	(34–78.2)	
Accuracy (95% C.I.)	68.6	(50.7–83.5)	
p-value	0.01		

D<sub>res</sub> = Distance of IdESI-SOZ from surgical resection (mm); Md = multiple daily; dw = daily-weekly; wm = weekly-monthly; T = temporal; extraT = extra-Temporal; l = lesional; nl = non-lesional; NPV = negative predictive value; PPV = positive predictive value; C.I. = Confidence Interval; MRI = Magnetic Resonance Imaging; ROC = Receiver operating characteristic; SF = seizure-free; NSF = non seizure-free; AUC = area under the curve; NPV = Negative Predictive Value; PPV = Positive Predictive Value.  
\* Resected above optimal cut-off (60%).

#### 4.2. Resecting the SOZ localized via low-density scalp EEG predicts seizure freedom

Electric source imaging is currently performed in few epilepsy centers (Mouthaan et al., 2016). Two perceived barriers are preventing its use on a larger scale: skepticism from epileptologists regarding its usefulness and apprehension regarding its practical implementation in clinical setting. Only recently, few prospective studies challenged this notion by showing that IdESI can provide additional non-redundant information in the presurgical evaluation of patients with epilepsy (Sharma et al., 2018; Foged et al., 2020). Our findings show that electric source imaging performed with IdEEG can localize the SOZ with sufficient accuracy in order to guide the placement of intracranial EEG leads. Yet, this does not help to determine the predictive value of IdEEG for each individual patient. To address this challenge, we first tested whether electric source imaging can localize epileptic generators, whose vicinity to resection may help in assessing the patient's prognosis. We found an association between IdESI-SOZ resection and outcome: the closer the IdESI-SOZ source locations were to resection, the better was the outcome (OR: 0.91), regardless from other clinical confounding variables. Secondly, we found that resection of at least 60% of the scalp dipoles allowed the prediction of good outcome with a sensitivity of 57.1% (95% CI, 34–78.2%), a specificity of 85.7% (95% CI, 57.2–98.2%) and an accuracy of 68.6% (95%CI, 50.7–83.5%). This finding highlights the reliability of IdESI-SOZ to non-invasively localize the epileptogenic zone with high precision, while preserving its predictive value in terms of outcome.

Our main findings are further supported by results from a recent meta-analysis which analyzed 25 ESI studies, of which six were ictal-ESI studies (Sharma et al., 2019). They found an overall accuracy of the source imaging methods varying between 50 and 74.84%, which is very close to the accuracy of IdESI-SOZ reported

in the present study (68.6%; 95% CI, 50.7–83.5%). These results contribute to the translation of IdESI-SOZ as prognostic biomarker of the epileptogenic zone for guiding surgery and highlight its predictive value in terms of outcome.

#### 4.3. Comparison of ECD with sLORETA

ECD is limited to localize multiple epileptic generators overlapping in time. Distributed source localization methods, such as sLORETA, may be superior alternatives in these scenarios (Iwasaki et al., 2002). We found here comparable results in the localization performance of IdESI-SOZ with ECD and sLORETA (Fig. 4E). Our findings are in line with previous studies showing similar localization performance for the irritative zone between ECD and distributed methods (dMSI and dSPM) (Tamilia et al., 2019; Pellegrino et al., 2018), and a large body of literature indicating that distributed source imaging methods are not necessarily superior to ECD, despite their high complexity level, but rather complementary (Plummer et al., 2010; Kovac et al., 2014; Beniczky et al., 2016). In our cohort, we observed a mean distance of 25.6 mm between sLORETA-SOZ and ECD. The two source imaging solutions yet presented a similar distance from resection: this notion suggests that ECD and sLORETA may point out at different proximal areas, which however present similar spatial relationship to the resection, indicating that the presurgical information provided by these techniques is comparable. Our findings further strengthen our hypothesis that IdESI-SOZ can predict each patient's surgical outcome and provide critical clinical information in guiding the placement of intracranial implantation in children with refractory epilepsy undergoing surgery. This is independent of whether the ECD or a distributed source localization method (i.e. sLORETA) would be used for the ESI.

#### 4.4. IdESI-SOZ guides intracranial implantation and surgical planning

We found an association between IdESI-SOZ concordance with intracranial EEG implantation and seizure freedom (OR: 2.2), in contrast to other localization techniques, which showed non-significant results (Fig. 5C). Moreover, as hypothesized, combining IdESI-SOZ with other localization techniques resulted in more accurate prognostic prediction; results from leave-one-out cross validation also suggest the superiority of IdESI-SOZ compared to other techniques. This finding highlights the additive value of IdESI-SOZ compared to the standard presurgical diagnostic workup performed in most epilepsy centers. Such additional information may have expanded or modified the zones to consider for intracranial sampling in NSF patients.

We also found that IdESI offers additive information about resection planning with respect to other presurgical evaluation techniques. This is in line with a recent study showing that IdESI-SOZ can provide non-redundant information in one third of surgical patients with refractory epilepsy (Foged et al., 2020). In particular, logistic regression showed that only IdESI-SOZ was predictive of patient's outcome compared to the other evaluation techniques. Interestingly, the concordance of the SOZ clinical reading (which was actually used to guide surgery) with the resection was not predictive of outcome, unlike IdESI-SOZ; this further highlights the additional value of the proposed methodology with respect to clinical standard. Finally, we found that the sublobar concordance of IdESI-SOZ with the clinical reading of SOZ from intracranial electrodes also predicted seizure-freedom with high accuracy (74.3%). This notion further confirms that IdESI-SOZ may provide additional pieces of information in guiding the clinical delineation of the SOZ.

## Concordance with Intracranial Coverage Decision



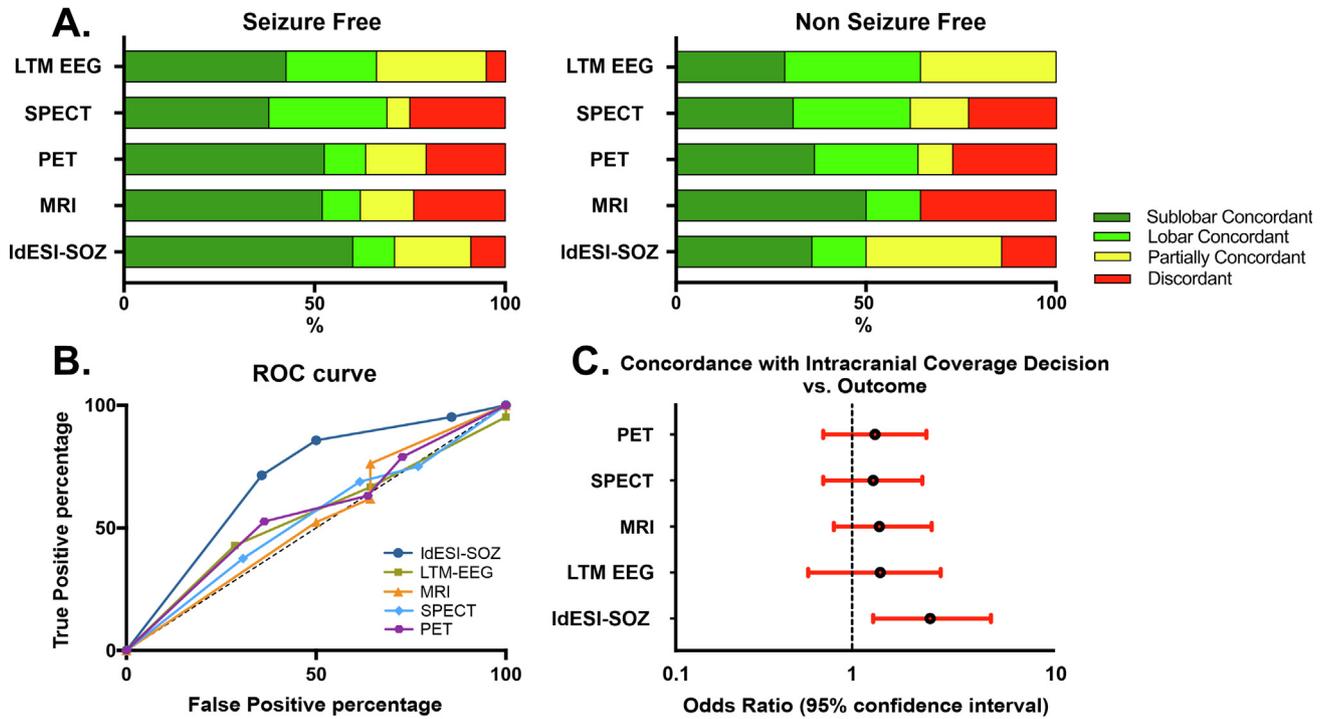

## Concordance with Resection



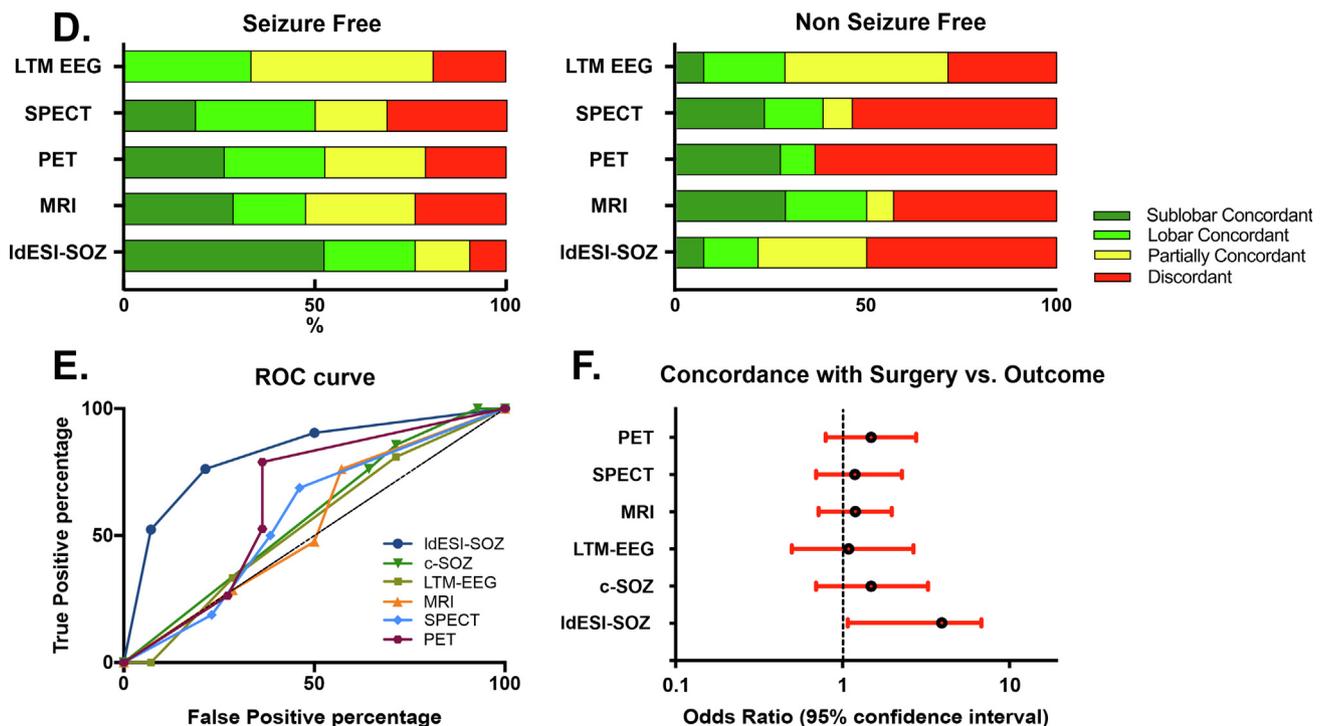

**Fig. 5. Added clinical value of Electric Source Imaging on Low-Density Scalp EEG (IdESI-SOZ) compared to other localization methods.** A. Frequency distribution of the level of concordance with the intracranial coverage decision (ICD) between different presurgical evaluations in seizure-free (SF) (left) and non-seizure-free (NSF) (right) patients. B. Receiver operating characteristic (ROC) curve analysis of every localization methods (sublobar concordance with ICD vs. outcome). Notice how the IdESI-SOZ presents the highest area under the curve (AUC = 0.7) among all the other localization techniques. C. Odds ratio and 95% confidence intervals for SF patients as defined by the sublobar concordance with the intracranial coverage area. By localization technique, the results indicate better prediction of good outcome for the IdESI-SOZ sublobar concordance with ICD (OR = 2.2). D. Frequency distribution of the level of concordance with surgical resection between different presurgical evaluations in SF (left) and NSF (right) patients. E. ROC curve analysis of every localization methods (sublobar concordance with surgical resection vs. surgical outcome). IdESI-SOZ presents the highest AUC (0.82) among all the other localization techniques and even compared to the standard clinical reading of seizure onset zone (SOZ) from intracranial electrodes (c-SOZ). F. Odds ratio and 95% confidence interval for SF patients as defined by the sublobar concordance with surgical resection. The results indicate significantly better prediction of good outcome for the IdESI-SOZ sublobar concordance with surgical resection (OR = 3.3). LTM EEG: long-term video EEG monitoring; MRI = Magnetic Resonance Imaging; PET = 18F-fluorodeoxyglucose positron emission tomography; SPECT = Single-Photon Emission Computed Tomography.

**Table 3**  
Additive value of electrical source imaging compared to other presurgical evaluations and clinical SOZ.

Modality	AUC(95% C.I.)*	NPV (%)	PPV (%)	Specificity (%)	Sensitivity (%)	Accuracy (%)	p-value (ROC)	Adjusted Odds Ratio(95% C.I.)	p-value (regression)
Concordance with Intracranial Coverage Decision vs. Outcome									
MRI	0.5 (0.47–0.52)	43.7	63.1	50	57.1	54.3	0.7	1.2 (0.7–2.2)	0.6
PET <sup>†</sup> (n = 22)	0.49 (0.47–0.52)	47.6	71.4	71.4	47.6	57.1	0.31	1.1 (0.6–2.1)	0.6
SPECT <sup>†</sup> (n = 21)	0.49 (0.48–0.50)	40	60	71.4	28.6	45.7	1	1.1 (0.6–2)	0.8
LTM EEG	0.49 (0.48–0.50)	45.5	69.2	72.4	42.8	54.3	0.49	1.2 (0.5–2.5)	0.7
IdESI-SOZ	0.7 (0.69–0.71)	75	60	64.3	71.4	68.6	0.08	2.2 (1.1–4.6)	0.03
PET + IdESI-SOZ <sup>†</sup> (n = 22)	0.72 (0.69–0.73)	57.1	64.3	28.6	85.7	62.9	<0.0001 (IdESI-SOZ vs. PET)‡		
SPECT + IdESI-SOZ <sup>†</sup> (n = 21)	0.7 (0.69–0.71)	50	62	21.4	85.7	60	<0.0001 (IdESI-SOZ vs. SPECT)‡		
MRI + IdESI-SOZ	0.69 (0.68–0.7)	57.1	64.3	28.6	85.7	62.9	<0.0001 (IdESI-SOZ vs. MRI)‡		
LTM EEG + IdESI-SOZ	0.71 (0.7–0.71)	57.1	64.3	28.6	85.7	62.9	<0.0001 (IdESI-SOZ vs. LTM EEG)‡		

Empirical ROC analysis and ordered logistic regression for “Concordance with surgery vs. surgical outcome”; LTM EEG: long-term video EEG monitoring; AUC: area under the curve; NPV: negative predictive value; PPV: positive predictive value; C.I.: confidence interval; MRI = Magnetic Resonance Imaging; FDG-PET = 18F-fluorodeoxyglucose positron emission tomography; SPECT = Single-Photon Emission Computed Tomography; IdESI-SOZ = Seizure Onset Zone localized with Electric Source Imaging on Low-Density Scalp EEG.

\* Derived by SVM classification and leave-one-out cross validation, optimal threshold = sublobar concordance with the reference.

† Patients with missing information were excluded from ROC curve and logistic regression analysis. ‡ Wilcoxon rank sum test between cross-validated AUCs.

#### 4.5. Limitations

The first limitation of our study is the non-randomized, retrospective nature of the study’s design: although we could establish the statistical relationship between ESI results and seizure outcome in retrospect, we were not able to directly evaluate the effect that ESI had on resection planning, and thus, on seizure outcome. Future prospective studies will reveal whether IdESI-SOZ will effectively improve the surgical management of children undergoing epilepsy surgery. Only patients who underwent intracranial EEG at our center and who had seizures with focal onset were included. This introduces a selection bias, since seizures with generalized discharges, electrodecremental pattern, or obscured by the presence of extensive artifacts were ultimately excluded. Furthermore, our eligible patients may represent another possible bias, since we excluded patients who had a one-stage resection without invasive long-term monitoring. Although possibly biased, our sample includes those cases where non-invasive tests did not provide enough information to plan surgery and that would possibly benefit the most from an additional analytical approach, as we propose in our study. Moreover, scalp EEG and intracranial EEG seizures were recorded during separate long-term monitoring sessions, which may have affected the localization accuracy estimation of IdESI-SOZ. Moreover, we employed a boundary elementary method for the forward model estimation; more detailed models (i.e. finite element models) may potentially achieve more precise localization results (Biro et al., 2014). ESI still presents technical challenges that may hamper clinical implementation as many epilepsy centers lack the necessary expertise to perform pre- and post-processing of ictal data. Fully automated source imaging methods may potentially minimize these technical obstacles (Baroumand et al., 2018; Koren et al., 2018; Vespa et al., 2020).

#### 4.6. Conclusion

This study shows that non-invasive ESI performed on ictal recordings with low-density EEG can facilitate the estimation of

the seizure onset zone and offer additive information on the placement of intracranial EEG electrodes and the margins of resection in children with refractory epilepsy undergoing epilepsy surgery. The resection of the seizure onset zone localized non-invasively with low-density scalp EEG is predictive of seizure freedom after epilepsy surgery. The use of ictal source imaging to interpret long-term EEG monitoring may offer a boost in the diagnostic armamentarium of several epilepsy centers who lack more advanced localization techniques (i.e. MEG or high-density EEG). Such an application may eventually increase the number of patients who are referred for epilepsy surgery and possibly improve their outcome.

#### CRedit authorship contribution statement

**Lorenzo Ricci:** Conceptualization, Methodology, Writing - original draft, Visualization. **Eleonora Tamilia:** Methodology, Validation, Writing - review & editing, Supervision. **Michel Alhilani:** Data curation. **Aliza Alter:** Validation. **M. Scott Perry:** Writing - review & editing. **Joseph R Madsen:** Resources. **Jurriaan M Peters:** Validation, Resources. **Phillip L Pearl:** Resources. **Christos Papadelis:** Conceptualization, Methodology, Validation, Data curation, Writing - original draft, Writing - review & editing, Visualization, Supervision.

#### Acknowledgments

This study was supported by the National Institute of Neurological Disorders & Stroke (R01NS104116-01A1, PI: C. Papadelis; and R21NS101373-01A1, PIs: C. Papadelis and S. Stufflebeam), the American Epilepsy Society Junior Investigator Research Award (PI: Papadelis; 2015) and the Faculty Career Development Award from Harvard Medical School (PI: Papadelis; 2014).

## Conflict of interest

None of the authors have potential conflict of interest to be disclosed. We confirm that we have read the Journal's position on issues involved in ethical publication and affirm that this report is consistent with those guidelines.

## Ethical Publication Statement

All the authors confirm that they have read the journal's position on issues involved in ethical publication and affirm that this report is consistent with those guidelines.

## Appendix A. Supplementary data

Supplementary data to this article can be found online at <https://doi.org/10.1016/j.clinph.2021.03.043>.

## References

- Agirre-Arrizubieta Z, Huiskamp GJM, Ferrier CH, Van Huffelen AC, Leijten FSS. Interictal magnetoencephalography and the irritative zone in the electrocorticogram. *Brain* 2009;132(11):3060–71.
- Alhilani M, Tamilia E, Ricci L, Ricci L, Grant PE, Madsen JR, et al. Ictal and interictal source imaging on intracranial EEG predicts epilepsy surgery outcome in children with focal cortical dysplasia. *Clin Neurophysiol* 2020;131(3):734–43.
- Almubarak S, Alexopoulos A, Von-Podewils F, Wang ZI, Kakisaka Y, Mosher JC, et al. The correlation of magnetoencephalography to intracranial EEG in localizing the epileptogenic zone: a study of the surgical resection outcome. *Epilepsy Res* 2014;108(9):1581–90.
- Baroumand AG, van Mierlo P, Strobbe G, Pinborg LH, Fabricius M, Rubboli G, et al. Automated EEG source imaging: A retrospective, blinded clinical validation study. *Clin Neurophysiol* 2018;129(11):2403–10.
- Barth DS, Sutherling W, Engel J, Beatty J. Neuromagnetic localization of epileptiform spike activity in the human brain. *Science* 1982;218(4575):891–4.
- Beniczky S, Lantz G, Rosenzweig I, Åkeson P, Pedersen B, Pinborg LH, et al. Source localization of rhythmic ictal EEG activity: a study of diagnostic accuracy following STARD criteria. *Epilepsia* 2013;54(10):1743–52.
- Beniczky S, Rosenzweig I, Scherg M, Jordanov T, Lanfer B, Lantz G, et al. Ictal EEG source imaging in presurgical evaluation: high agreement between analysis methods. *Seizure* 2016;43:1–5.
- Biro G, Spinelli L, Vulliémou S, Mégevand P, Brunet D, Seeck M, et al. Head model and electrical source imaging: a study of 38 epileptic patients. *NeuroImage Clin* 2014;5:77–83.
- Chu CJ. High density EEG—What do we have to lose?. *Clin Neurophysiol* 2015;126(3):433.
- Cossu M, Cardinale F, Castana L, Citterio A, Francione S, Tassi L, et al. Stereoelectroencephalography in the presurgical evaluation of focal epilepsy: a retrospective analysis of 215 procedures. *Neurosurgery* 2005;57(4):706–18.
- Dale AM, Fischl B, Sereno MI. Cortical surface-based analysis: I. Segmentation and surface reconstruction. *NeuroImage* 1999;9(2):179–94.
- DeLong ER, DeLong DM, Clarke-Pearson DL. Comparing the areas under two or more correlated receiver operating characteristic curves: a nonparametric approach. *Biometrics* 1988;837–45.
- Duez L, Tankisi H, Hansen PO, Sidenius P, Sabers A, Pinborg LH, et al. Electromagnetic source imaging in presurgical workup of patients with epilepsy: A prospective study. *Neurology* 2019;92(6):e576–86.
- Engel Jr J. Intracerebral recordings: organization of the human epileptogenic region. *J Clin Neurophysiol* 1993a;10(1):90–8.
- Engel Jr J. Outcome with respect to epileptic seizures. *Surgical Treatment of the Epilepsies* 1993:609–21.
- Foged MT, Martens T, Pinborg LH, Hamrouni N, Litman M, Rubboli G, et al. Diagnostic added value of electrical source imaging in presurgical evaluation of patients with epilepsy: A prospective study. *Clin Neurophysiol* 2020;131(1):324–9. <https://doi.org/10.1016/j.clinph.2019.07.031>.
- Fujiwara H, Greiner HM, Hemasilpin N, Lee KH, Holland-Bouley K, Arthur T, et al. Ictal MEG onset source localization compared to intracranial EEG and outcome: improved epilepsy presurgical evaluation in pediatrics. *Epilepsy Res* 2012;99(3):214–24.
- Gotman J, Levitova V, Farine B. Graphic representation of the EEG during epileptic seizures. *Electroencephalogr Clin Neurophysiol* 1993;87(4):206–14.
- Gramfort A, Papadopoulos T, Olivi E, Clerc M. OpenMEEG: opensource software for quasistatic bioelectromagnetics. *Biomed Eng Online* 2010;9(1):45.
- Hämäläinen M, Hari R, Ilmoniemi RJ, Knuutila J, Lounasmaa OV. Magnetoencephalography—theory, instrumentation, and applications to noninvasive studies of the working human brain. *Rev Mod Phys* 1993;65(2):413.
- Holmes CJ, Hoge R, Collins L, Woods R, Toga AW, Evans AC. Enhancement of MR images using registration for signal averaging. *J Comput Assist Tomogr* 1998;22(2):324–33.
- Iwasaki M, Nakasato N, Shamoto H, Nagamatsu K, Kanno A, Hatanaka K, et al. Surgical implications of neuromagnetic spike localization in temporal lobe epilepsy. *Epilepsia* 2002;43(4):415–24.
- Knowlton RC, Laxer KD, Aminoff MJ, Roberts TP, Wong ST, Rowley HA. Magnetoencephalography in partial epilepsy: clinical yield and localization accuracy. *Ann Neurol* 1997;42(4):622–31.
- Koren J, Gritsch G, Pirker S, Herta J, Perko H, Kluge T, et al. Automatic ictal onset source localization in presurgical epilepsy evaluation. *Clin Neurophysiol* 2018;129(6):1291–9.
- Kovac S, Chaudhary UJ, Rodionov R, Mantoan L, Scott CA, Lemieux L, et al. Ictal EEG source imaging in frontal lobe epilepsy leads to improved lateralization compared with visual analysis. *J Clin Neurophysiol* 2014;31(1):10–20.
- Lüders HO, Najm I, Nair D, Widess-Walsh P, Bingman W. The epileptogenic zone: general principles. *Epileptic Disord* 2006;8(2):1–9.
- van Mierlo P, Strobbe G, Keereman V, Biro G, Gadeyne S, Gschwind M, et al. Automated long-term EEG analysis to localize the epileptogenic zone. *Epilepsia Open* 2017;2(3):322–33.
- Mouthaan BE, Rados M, Barsi P, Boon P, Carmichael DW, Carrette E, et al. Current use of imaging and electromagnetic source localization procedures in epilepsy surgery centers across Europe. *Epilepsia* 2016;57(5):770–6.
- Nemtsas P, Biro G, Pittau F, Michel CM, Schaller K, Vulliémou S, et al. Source localization of ictal epileptic activity based on high-density scalp EEG data. *Epilepsia* 2017;58(6):1027–36.
- Ono M, Kubik S, Abernathy CD. Atlas of the cerebral sulci. New York: Thieme Medical Publishers Inc; 1990.
- Pascual-Marqui RD, Michel CM, Lehmann D. Low resolution electromagnetic tomography: a new method for localizing electrical activity in the brain. *Int J Psychophysiol* 1994;18(1):49–65.
- Pellegrino G, Hedrich T, Chowdhury R, Hall JA, Lina JM, Dubeau F, et al. Source localization of the seizure onset zone from ictal EEG/MEG data. *Hum Brain Mapp* 2016;37(7):2528–46.
- Pellegrino G, Hedrich T, Chowdhury RA, Hall JA, Dubeau F, Lina J, et al. Clinical yield of magnetoencephalography distributed source imaging in epilepsy: A comparison with equivalent current dipole method. *Hum Brain Mapp* 2018;39(1):218–31.
- Plummer C, Vogrin SJ, Woods WP, Murphy MA, Cook MJ, Liley DTJ. Interictal and ictal source localization for epilepsy surgery using high-density EEG with MEG: a prospective long-term study. *Brain* 2019;142(4):932–51.
- Plummer C, Wagner M, Fuchs M, Harvey AS, Cook MJ. Dipole versus distributed EEG source localization for single versus averaged spikes in focal epilepsy. *J Clin Neurophysiol* 2010;27(3):141–62.
- Prabhu S, Mahomed N. Imaging of intractable paediatric epilepsy. *SA J Radiol* 2015;19(2).
- Rikir E, Koessler L, Gavaret M, Bartolomei F, Colnat-Coulbois S, Vignal J, et al. Electrical source imaging in cortical malformation-related epilepsy: A prospective EEG-SEEG concordance study. *Epilepsia* 2014;55(6):918–32.
- Rosenow F, Lüders H. Presurgical evaluation of epilepsy. *Brain* 2001;124(9):1683–700.
- Russo A, Jayakar P, Lallas M, Miller I, Hyslop A, Korman B, et al. The diagnostic utility of 3D electroencephalography source imaging in pediatric epilepsy surgery. *Epilepsia* 2016;57(1):24–31.
- Ryvlin P, Cross JH, Rheims S. Epilepsy surgery in children and adults. *Lancet Neurol* 2014;13(11):1114–26.
- Seeck M, Koessler L, Bast T, Leijten F, Michel C, Baumgartner C, et al. The standardized EEG electrode array of the IFCN. *Clin Neurophysiol* 2017;128(10):2070–7.
- Sharma P, Scherg M, Pinborg LH, Fabricius M, Rubboli G, Pedersen B, et al. Ictal and interictal electric source imaging in pre-surgical evaluation: a prospective study. *Eur J Neurol* 2018;25(9):1154–60.
- Sharma P, Seeck M, Beniczky S. Accuracy of Interictal and Ictal Electric and Magnetic Source Imaging: A Systematic Review and Meta-Analysis. *Front Neurol* 2019;10:1250. <https://doi.org/10.3389/fneur.2019.01250>.
- Sohrabpour A, Cai Z, Ye S, Brinkmann B, Worrell G, He B. Noninvasive electromagnetic source imaging of spatiotemporally distributed epileptogenic brain sources. *Nat Commun* 2020;11(1):1–15.
- Song J, Davey C, Poulsen C, Luu P, Turovets S, Anderson E, et al. EEG source localization: sensor density and head surface coverage. *J Neurosci Methods* 2015;256:9–21.
- Staljanens W, Strobbe G, Van Hohen R, Keereman V, Gadeyne S, Carrette E, et al. EEG source connectivity to localize the seizure onset zone in patients with drug resistant epilepsy. *NeuroImage Clin* 2017;16:689–98.
- Stefan H, Hummel C, Scheler G, Genow A, Druschky K, Tilz C, et al. Magnetic brain source imaging of focal epileptic activity: a synopsis of 455 cases. *Brain* 2003;126(11):2396–405.
- Tadel F, Baillet S, Mosher JC, Pantazis D, Leahy RM. Brainstorm: a user-friendly application for MEG/EEG analysis. *Comput Intell Neurosci* 2011;2011:8.
- Tamilia E, Alhilani M, Tanaka N, Tsuboyama M, Peters JM, Grant PE, et al. Assessing the localization accuracy and clinical utility of electric and magnetic source imaging in children with epilepsy. *Clin Neurophysiol* 2019;130(4):491–504. <https://doi.org/10.1016/j.clinph.2019.01.009>.
- Tamilia E, Dirodi M, Alhilani M, Grant PE, Madsen JR, Stufflebeam SM, et al. Scalp ripples as prognostic biomarkers of epileptogenicity in pediatric surgery. *Ann Clin Transl Neurol* 2020;7(3):329–42. <https://doi.org/10.1002/acn3.50994>.

Tamilia E, Park EH, Percivati S, Bolton J, Taffoni F, Peters JM, et al. Surgical resection of ripple onset predicts outcome in pediatric epilepsy. *Ann Neurol* 2018;84(3):331–46.

Télliez-Zenteno JF, Dhar R, Wiebe S. Long-term seizure outcomes following epilepsy surgery: a systematic review and meta-analysis. *Brain* 2005;128(5):1188–98.

Verma A, Radtke R. EEG of partial seizures. *J Clin Neurophysiol* 2006;23(4):333–9.

Vespa S, Baroumand AG, Santos SF, Vrielynck P, de Tourtchaninoff M, Feys O, et al. Ictal EEG source imaging and connectivity to localize the seizure onset zone in extratemporal lobe epilepsy. *Seizure* 2020;78:18–30.

Zhdanov A, Atluri S, Wong W, Vaghei Y, Daskalakis ZJ, Blumberger DM, et al. Use of Machine Learning for Predicting Escitalopram Treatment Outcome From Electroencephalography Recordings in Adult Patients With Depression. *JAMA Netw Open* 2020;3(1). e1918377–e1918377.